

Case of the Month

“David”

- 6yo QH gelding lesson horse
- H/o chronic intermittent mild right forelimb lameness and "bench knee" confirmation
- Presented for acute onset severe RF lameness (4/5).
- Palpation: moderate middle carpal joint swelling effusion, no heat.
- Positive to carpal flexion.
- Diagnostic anesthesia: 60% improve with IA middle carpal joint

Radiographs



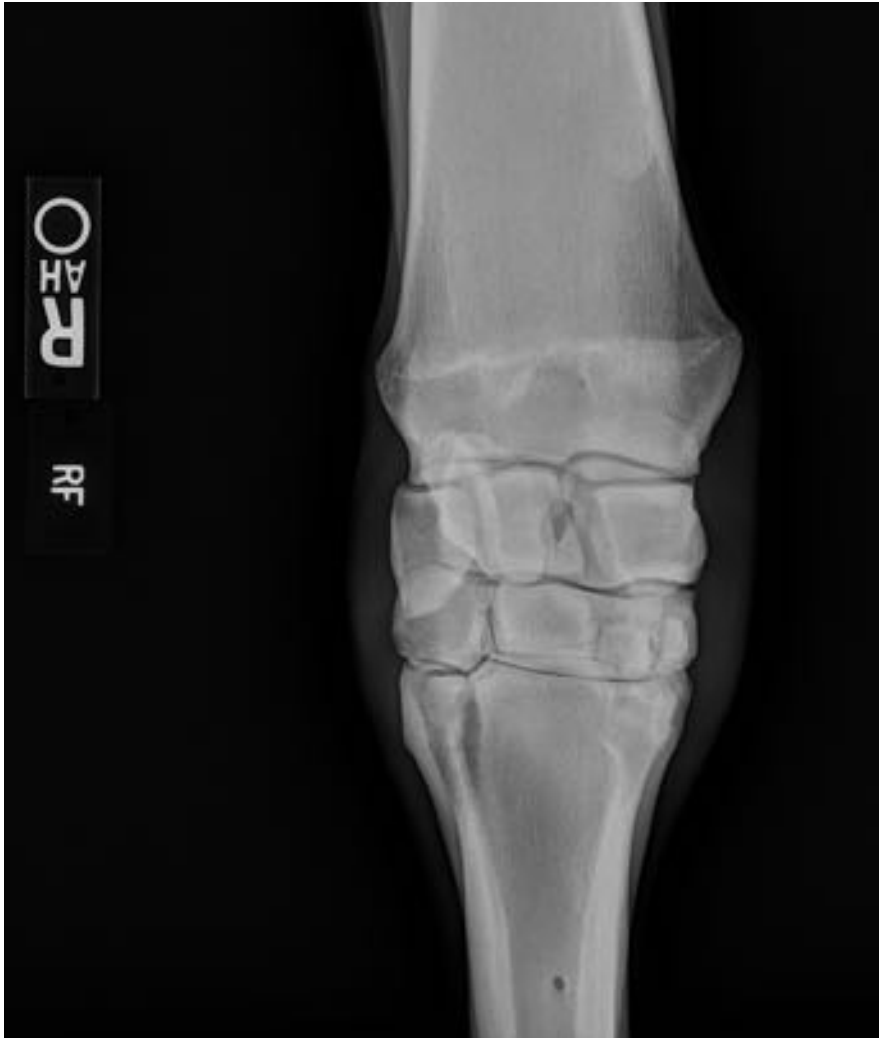

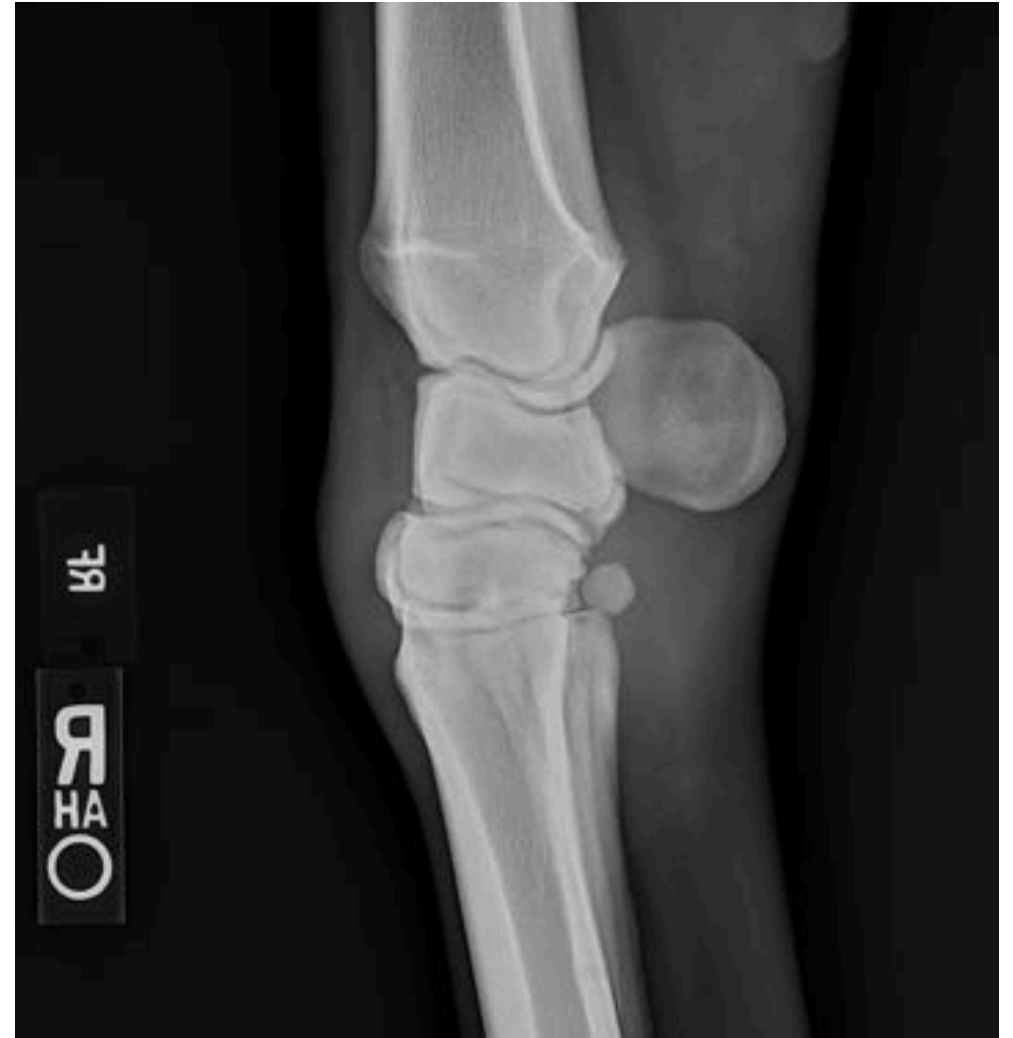

Radiographs



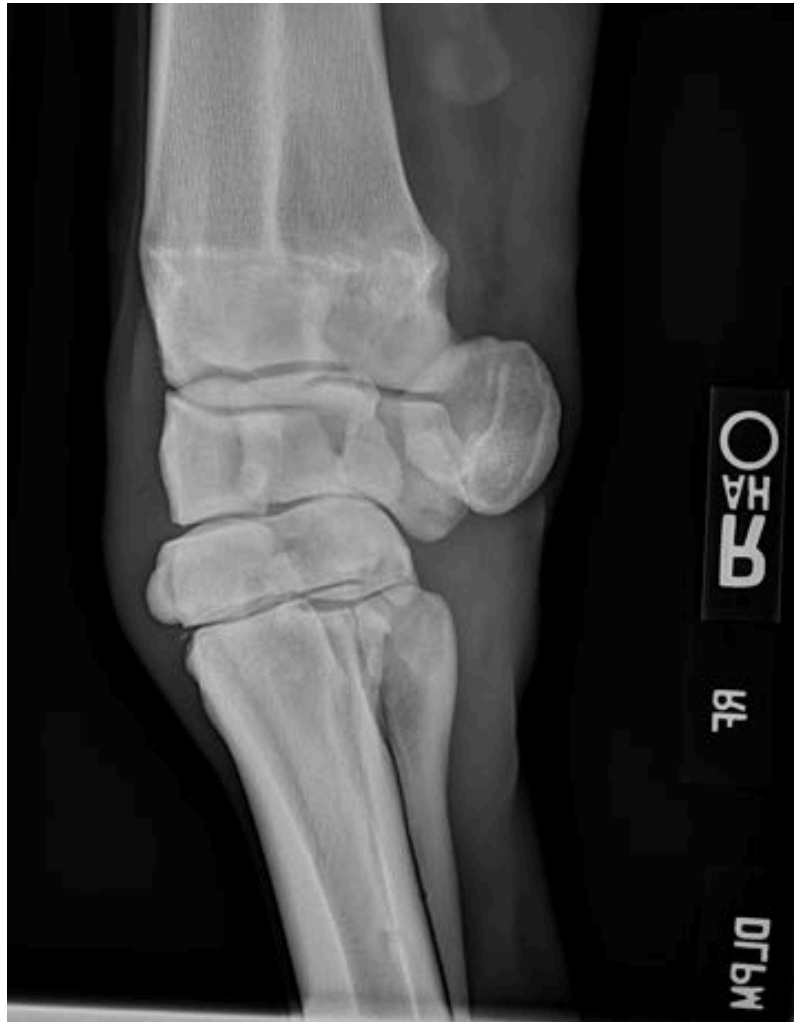

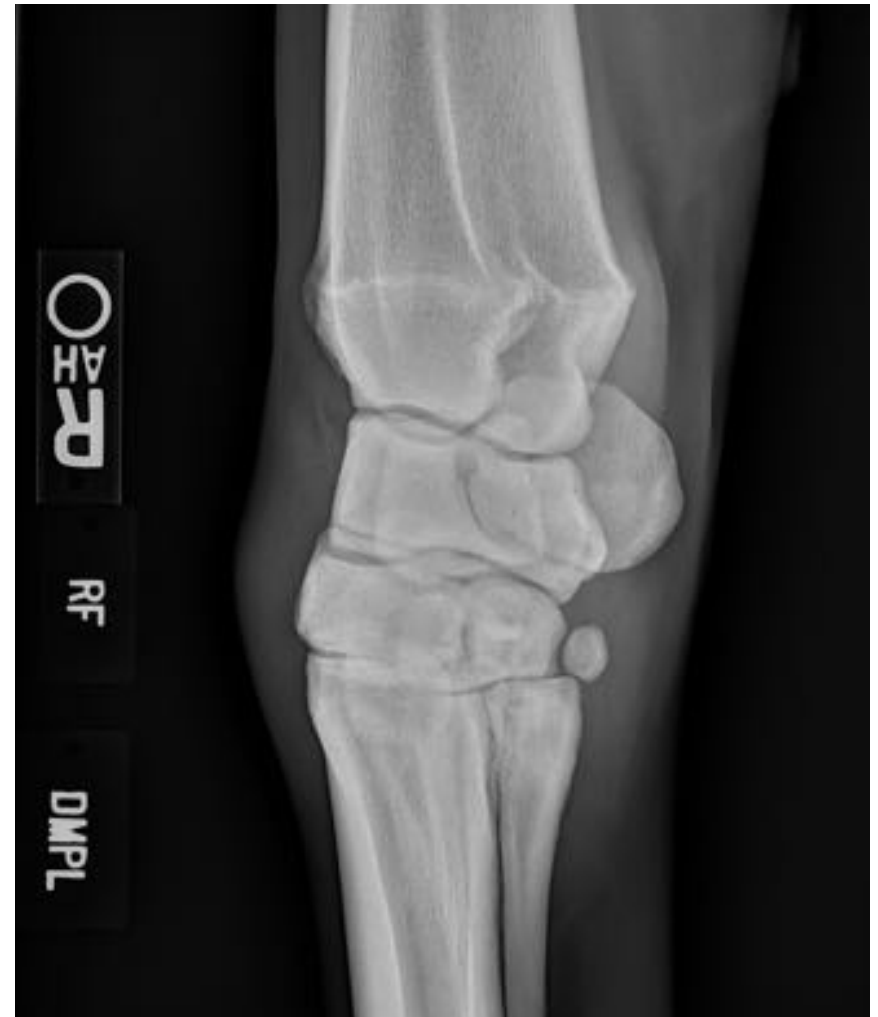

Radiographs

