

**Signalment:**

An 18 month old female spayed Pug

**History:**

Two day history of coughing

**Physical Examination:**

Tachypnea and coughing and decreased lung sounds in the left cranial thorax

**Available Study:**

Left and right lateral and ventrodorsal projections of the thorax



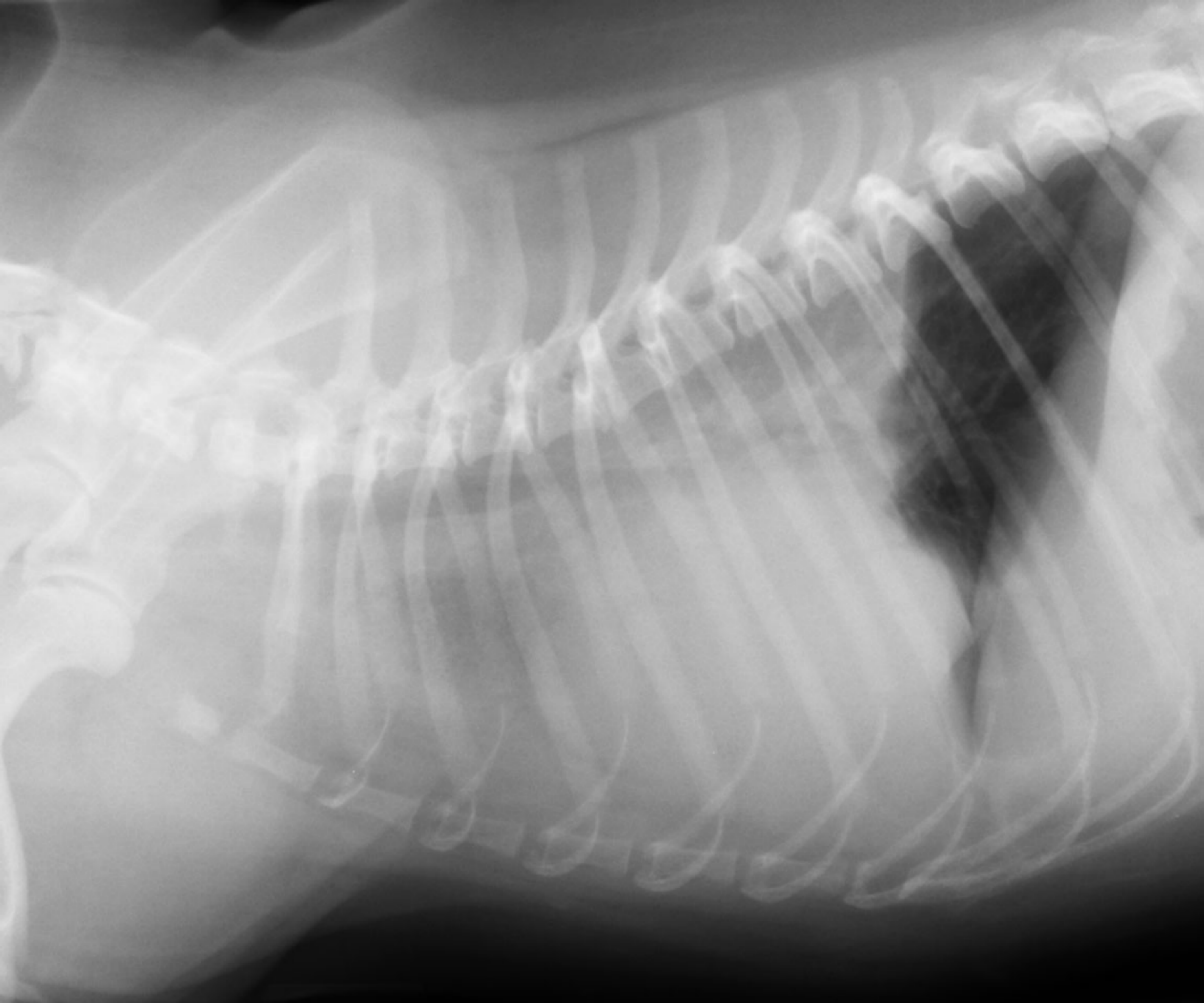

R



